

# CONTRASTS

## BARIUM PASTE 20ML

Barium Sulphate, radiopaque paste that provides excellent radiographic visualization of the true hoof wall. The tube contains 20mls of paste. The paste appears as an opaque (white line) on the image, when applied in a continuous bead from the coronary band to the ground surface. Due to the very thin depth of horn at the most proximal crown of the hoof wall the actual horn margin is rarely visible on even the softest penetrating views.

[Read More](#)

**CODE** C-GEN1010

**Categories:** [Contrasts](#), [Lead Letters](#), [Markers](#), [Scaling Tools](#), [Skin Markers](#)

**Tags:** [barium](#), [contrast](#), [equine](#), [hoof](#), [laminitis](#), [lateromedial](#)





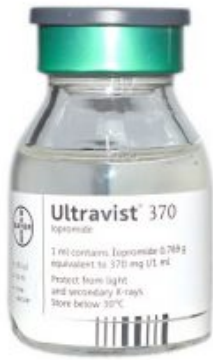

## ULTRAVIST 370 (1 X 200ML)

### Ultravist 370 (1 x 200ml) \*NON IONIC

Ultravist is an injectable contrast medium (a dye) which contains iodine. It is used to clearly show on X-rays the area of your body that your doctor wants to investigate, for example, your kidney, bladder, heart, vessels or spinal cord.

**CTN = (1 x 200ml)**

[Read More](#)

**CODE** EZDR108

**Category:** [Contrasts](#)

**Tags:** [barium](#), [contrasts](#), [Injectables](#), [non ionic](#), [Oral Bariums and Contrasts](#), [Ultravist](#)



# MARKERS

## BARIUM PASTE 20ML

Barium Sulphate, radiopaque paste that provides excellent radiographic visualization of the true hoof wall. The tube contains 20mls of paste. The paste appears as an opaque (white line) on the image, when applied in a continuous bead from the coronary band to the ground surface. Due to the very thin depth of horn at the most proximal crown of the hoof wall the actual horn margin is rarely visible on even the softest penetrating views.

[Read More](#)

**CODE** C-GEN1010

**Categories:** [Contrasts](#), [Lead Letters](#), [Markers](#), [Scaling Tools](#), [Skin Markers](#)

**Tags:** [barium](#), [contrast](#), [equine](#), [hoof](#), [laminitis](#), [lateromedial](#)





# LEAD LETTERS

## BARIUM PASTE 20ML

Barium Sulphate, radiopaque paste that provides excellent radiographic visualization of the true hoof wall. The tube contains 20mls of paste. The paste appears as an opaque (white line) on the image, when applied in a continuous bead from the coronary band to the ground surface. Due to the very thin depth of horn at the most proximal crown of the hoof wall the actual horn margin is rarely visible on even the softest penetrating views.

[Read More](#)

**CODE** C-GEN1010

**Categories:** [Contrasts](#), [Lead Letters](#), [Markers](#), [Scaling Tools](#), [Skin Markers](#)

**Tags:** [barium](#), [contrast](#), [equine](#), [hoof](#), [laminitis](#), [lateromedial](#)





# SCALING TOOLS

## BARIUM PASTE 20ML

Barium Sulphate, radiopaque paste that provides excellent radiographic visualization of the true hoof wall. The tube contains 20mls of paste. The paste appears as an opaque (white line) on the image, when applied in a continuous bead from the coronary band to the ground surface. Due to the very thin depth of horn at the most proximal crown of the hoof wall the actual horn margin is rarely visible on even the softest penetrating views.

[Read More](#)

**CODE** C-GEN1010

**Categories:** [Contrasts](#), [Lead Letters](#), [Markers](#), [Scaling Tools](#), [Skin Markers](#)

**Tags:** [barium](#), [contrast](#), [equine](#), [hoof](#), [laminitis](#), [lateromedial](#)







## SKIN MARKERS

### BARIUM PASTE 20ML

Barium Sulphate, radiopaque paste that provides excellent radiographic visualization of the true hoof wall. The tube contains 20mls of paste. The paste appears as an opaque (white line) on the image, when applied in a continuous bead from the coronary band to the ground surface. Due to the very thin depth of horn at the most proximal crown of the hoof wall the actual horn margin is rarely visible on even the softest penetrating views.

[Read More](#)

**CODE** C-GEN1010

**Categories:** [Contrasts](#), [Lead Letters](#), [Markers](#), [Scaling Tools](#), [Skin Markers](#)

**Tags:** [barium](#), [contrast](#), [equine](#), [hoof](#), [laminitis](#), [lateromedial](#)





